

By Siffi (Siffi) cheatography.com/siffi/

Not published yet. Last updated 7th May, 2021. Page 1 of 100.



Hamstrings

Consists of:



By **Siffi** (Siffi) cheatography.com/siffi/

Not published yet. Last updated 7th May, 2021. Page 2 of 100.



#### Hamstrings (cont)

- Bicep Femoris



By **Siffi** (Siffi) cheatography.com/siffi/

Not published yet. Last updated 7th May, 2021. Page 3 of 100. Sponsored by **ApolloPad.com**Everyone has a novel in them. Finish Yours!



#### Hamstrings (cont)

- Semimembranosus



By **Siffi** (Siffi) cheatography.com/siffi/

Not published yet. Last updated 7th May, 2021. Page 4 of 100. Sponsored by **ApolloPad.com**Everyone has a novel in them. Finish Yours!



Hamstrings (cont)

-Semitendinosus



By **Siffi** (Siffi) cheatography.com/siffi/

Not published yet. Last updated 7th May, 2021. Page 5 of 100. Sponsored by **ApolloPad.com**Everyone has a novel in them. Finish
Yours!



#### Bicep Femoris

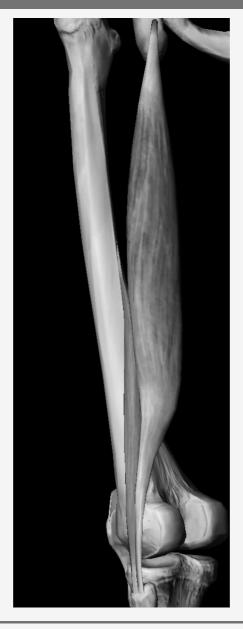

Origin: Long head: inferomedial upper area of the ischial tuberosity and sacrotuberous ligament

Short head: lateral lip of linea aspera

Insertion: Head of the fibula

NS: Long head: Tibial nerve Short head: Common fibular nerve

Action: Flexes know joint, laterally rotates knee joint when knee is flexed, long head extends hip joint



By **Siffi** (Siffi) cheatography.com/siffi/

Not published yet. Last updated 7th May, 2021. Page 6 of 100.



#### Semimembronous

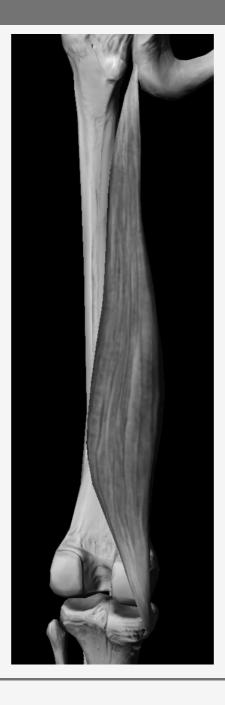

Origin: Ischial Tuberosity

Insertion: Medial condyle of femur NS: Tibial part of sciatic nerve (L5 -S2) Actions: Extends hip and flexes knee



By **Siffi** (Siffi) cheatography.com/siffi/

Not published yet. Last updated 7th May, 2021. Page 7 of 100.



#### Semitendinosus

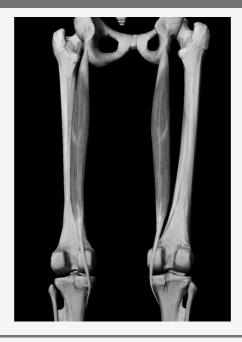

Origin: Tuberosity of the ischium

**Insertion:** Per anserinus **NS:** Sciatic (tibial L5-S2)

Action: Flexion of knee, extension of the hip joint



By **Siffi** (Siffi) cheatography.com/siffi/

Not published yet. Last updated 7th May, 2021. Page 8 of 100.



#### Hamstring TrPs

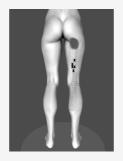

C B

By **Siffi** (Siffi) cheatography.com/siffi/

Not published yet. Last updated 7th May, 2021. Page 9 of 100.



#### Sartorius

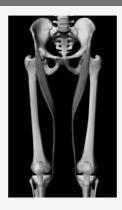

Origin: ASIS

Insertion: Anteromedial surface of the proximal tibia (pes anserinus)

NS: Femoral nerve L2-L3

Action: Flexion, Abduction and lateral rotation of the hip and flexion of the knee



By **Siffi** (Siffi) cheatography.com/siffi/

Not published yet. Last updated 7th May, 2021. Page 10 of 100.



#### Sartorius - Palpation

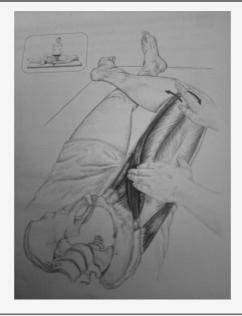



By **Siffi** (Siffi) cheatography.com/siffi/

Not published yet. Last updated 7th May, 2021. Page 11 of 100.



#### Sartorius TrPs



- Usually superficial sharp/tingling pain
- Rarely seen alone as a myofascial pain producer
- Sleeping/lying with hips and knees flexed can cause TrPs in this muscle
- Active during seated cycling
- Consider this muscle in patients with meralgia paraesthetica along with quads and iliacus



By **Siffi** (Siffi) cheatography.com/siffi/

Not published yet. Last updated 7th May, 2021. Page 12 of 100.



#### Tensor Fascia Lata (TFL)

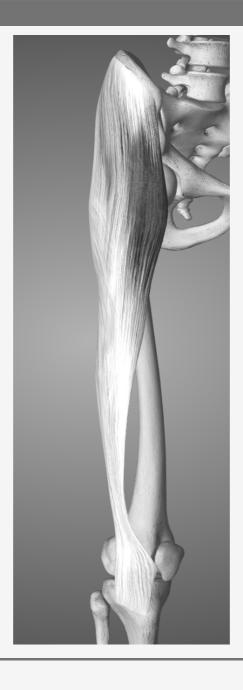

Origin: ASIS

Insertion: Iliotibial tract

NS: Superior Gluteal nerve (L4-S1)

Action: Hip - Flexion, medial rotation, abduction Knee- Lateral rotation Torso - Stabilisation



By **Siffi** (Siffi) cheatography.com/siffi/

Not published yet. Last updated 7th May, 2021. Page 13 of 100.



#### TFL and ITB palpation

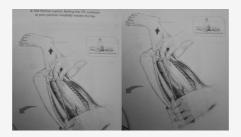



By **Siffi** (Siffi) cheatography.com/siffi/

Not published yet. Last updated 7th May, 2021. Page 14 of 100.



#### TFL TrP

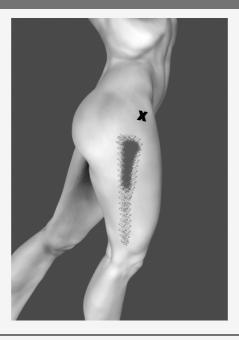

- Can be misdiagnosed as tronchanteric bursitis
- Running/walking on sloped surfaces increase risk of TrPs
- Tightness of TFL can lead to a short leg when prone/supine
- TrPs in anterior glut mini can lead to TrPs in TFL
- Tight QL, TFL overpower weak/inhibited Glut med leads to lumbar lordosis deal with tight muscles first before strengthening glut med



By **Siffi** (Siffi) cheatography.com/siffi/

Not published yet. Last updated 7th May, 2021. Page 15 of 100.



Quadriceps

Consists of:



By **Siffi** (Siffi) cheatography.com/siffi/

Not published yet. Last updated 7th May, 2021. Page 16 of 100. Sponsored by **ApolloPad.com**Everyone has a novel in them. Finish
Yours!



#### Quadriceps (cont)

- Rectus Femoris



By **Siffi** (Siffi) cheatography.com/siffi/

Not published yet. Last updated 7th May, 2021. Page 17 of 100. Sponsored by **ApolloPad.com**Everyone has a novel in them. Finish
Yours!



#### Quadriceps (cont)

- Vastus Intermedius



By **Siffi** (Siffi) cheatography.com/siffi/

Not published yet. Last updated 7th May, 2021. Page 18 of 100. Sponsored by **ApolloPad.com**Everyone has a novel in them. Finish
Yours!



#### Quadriceps (cont)

- Vastus Lateralis



By **Siffi** (Siffi) cheatography.com/siffi/

Not published yet. Last updated 7th May, 2021. Page 19 of 100.



Quadriceps (cont)

- Vastus medialis



By **Siffi** (Siffi) cheatography.com/siffi/

Not published yet. Last updated 7th May, 2021. Page 20 of 100. Sponsored by **ApolloPad.com**Everyone has a novel in them. Finish
Yours!



#### Rectus Femoris

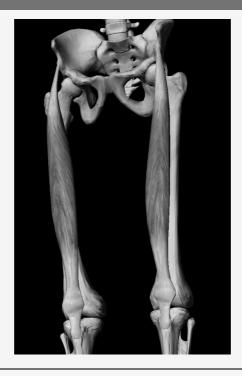

Origin: AllS and bony ridge Insertion: Patellar tendon NS: Femoral nerve L2-L4

Action: Knee extension, Hip flexion



By **Siffi** (Siffi) cheatography.com/siffi/

Not published yet. Last updated 7th May, 2021. Page 21 of 100.



#### Rectus Femoris TrPs

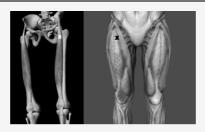

- Felt deep in knee joint
- Wakes pt up at night pain infront of patella and lower anterior thigh
- Knee pain + sense of weakness going down stairs
- Can diminishe the L4 reflex
- Secondary TrPs in other quad muscles and iliopsoas major



By **Siffi** (Siffi) cheatography.com/siffi/

Not published yet. Last updated 7th May, 2021. Page 22 of 100.



#### Vastus Intermedius

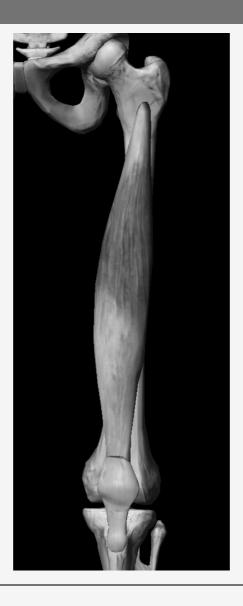

Origin: Anteriolateral femur Insertion: Patella tendon NS: Femoral nerve L2-L4 Action: Extension of the knee

Articulus genu - small muscle , usually blends in VI, thought to retract synovial suprapatellar bursa proximal during extension



By **Siffi** (Siffi) cheatography.com/siffi/

Not published yet. Last updated 7th May, 2021. Page 23 of 100.



#### Vastus Intermedius TrPs

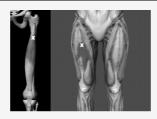

- TrPs cause difficulty straightening the knee
- Buckling knee can be TrPs in vastus intermedius and 2 heads of gastrocnemius



By **Siffi** (Siffi) cheatography.com/siffi/

Not published yet. Last updated 7th May, 2021. Page 24 of 100.



#### Vastus Lateralis

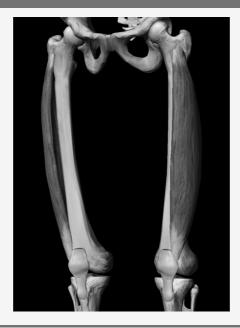

The largest of the quads

Origin: GT, intertrochanteric line and linea aspera of the femur

**Insertion**: Patella tendon **NS**: Femoral nerve L2-L4

Action: Extends and stabilise knee



By **Siffi** (Siffi) cheatography.com/siffi/

Not published yet. Last updated 7th May, 2021. Page 25 of 100.



#### Vastus Lateralis TrP



- Lying on affected side can disturb sleep
- TrP can cause stuck patella syndrome (patella loses all passive movement stiff leg and dragging foot)
- Anterior fibres of Glut mini can cause satellite Trps in VL

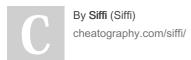

Not published yet. Last updated 7th May, 2021. Page 26 of 100.



#### Vastus Medialis

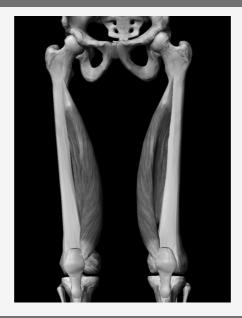

Origin: Medial side of femur Insertion: Quads tendon NS: Femoral Nerve L2-L4 Action: Extends knee



By **Siffi** (Siffi) cheatography.com/siffi/

Not published yet. Last updated 7th May, 2021. Page 27 of 100.



#### Vastus Medialis TrP



- Produce toothache like pain deep in the knee joint that interrupts sleep, pain fades over weeks and then buckling and weakness occurs
- Excessive pronation of the foot and Morton's foot can lead to TrPs in this muscle



By **Siffi** (Siffi) cheatography.com/siffi/

Not published yet. Last updated 7th May, 2021. Page 28 of 100.



#### Pectineus

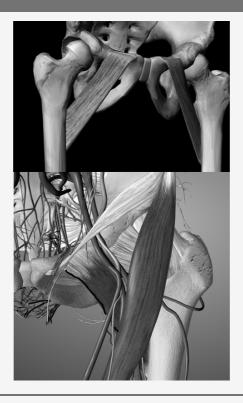

Location of the Pectineus (black)

Origin: Pectineal line of the pubic bone
Insertion: Pectineal line of the femur

NS: Femoral Nerve L2-L3 and accessory obturator L3

Action: Adduction and flexion of the thigh



By **Siffi** (Siffi) cheatography.com/siffi/

Not published yet. Last updated 7th May, 2021. Page 29 of 100.



#### Pectineus - Palpation

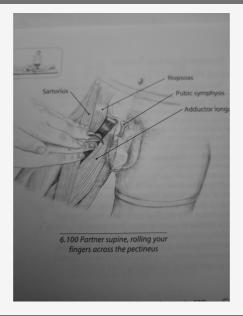

- Hip slightly flexed and lateral rotated
- Pt adducts hip slightly
- Slide off adductor tendon laterally



By **Siffi** (Siffi) cheatography.com/siffi/

Not published yet. Last updated 7th May, 2021. Page 30 of 100.



#### Pectineus TrP



- Should be checked for TrPs after treating ilipsoas and adductor TrPs



By **Siffi** (Siffi) cheatography.com/siffi/

Not published yet. Last updated 7th May, 2021. Page 31 of 100.



#### Adductor Brevis



Origin: Anterior surface of inferior Ramus and body of the pubis

Insertion: Lesser tronchanter and linea aspera

NS: Obturator nerve L2-L3

Action: Adducts thigh, controls leg swing through gait cycle and postural control



By **Siffi** (Siffi) cheatography.com/siffi/

Not published yet. Last updated 7th May, 2021. Page 32 of 100.



#### Adductor Brevis TrPs





By **Siffi** (Siffi) cheatography.com/siffi/

Not published yet. Last updated 7th May, 2021. Page 33 of 100.



#### Adductor Longus

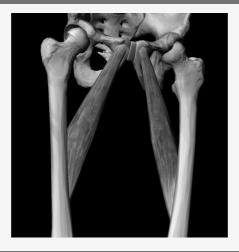

Origin: Pubic body, below pubic crest Insertion: Middle 1/3 of linea aspera NS: Anterior branch obturator nerve L2-L4 Action: Adduction of hip, flexion of hip joint



By **Siffi** (Siffi) cheatography.com/siffi/

Not published yet. Last updated 7th May, 2021. Page 34 of 100.



Adductor Longus TrPs

Same as Adductor Brevis



By **Siffi** (Siffi) cheatography.com/siffi/

Not published yet. Last updated 7th May, 2021. Page 35 of 100.



#### Adductor Longus TrPs (cont)

- Common cause of groin pain



By **Siffi** (Siffi) cheatography.com/siffi/

Not published yet. Last updated 7th May, 2021. Page 36 of 100.



#### Adductor Longus TrPs (cont)

- Adductor longus bilateral TrPs can occur in horse riders - check for lumbar lesions



By **Siffi** (Siffi) cheatography.com/siffi/

Not published yet. Last updated 7th May, 2021. Page 37 of 100.



#### Adductor Magnus

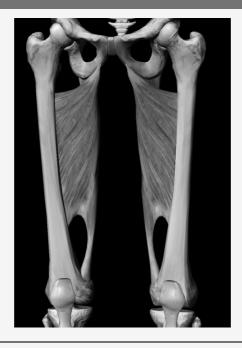

Origin: Pubis, tuberosity of ischium

Insertion: Linea Aspera and adductor tubercle of femur

NS: Posterior branch of obturator nerve and sciatic nerve (L2-L4)

Action: Both portions adduct hip, hip flexion (adductor portion), Ext hip (Hamstring portion)



By **Siffi** (Siffi) cheatography.com/siffi/

Not published yet. Last updated 7th May, 2021. Page 38 of 100.



#### Adductor magnus TrPs

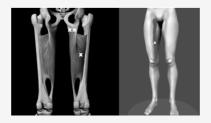

- TrP below pubic bone can refer pain into rectum, pubic bone, vagina or bladder pain is sharp and shooting
- Adductor Magnus active when climbing stairs, inactive when descending



By **Siffi** (Siffi) cheatography.com/siffi/

Not published yet. Last updated 7th May, 2021. Page 39 of 100. Sponsored by **ApolloPad.com**Everyone has a novel in them. Finish
Yours!



#### Gracilis

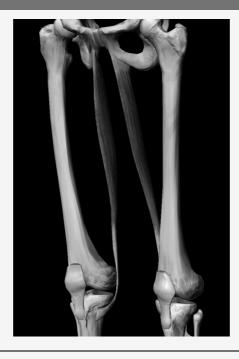

Origin: Ischiopubic Ramus Insertion: Tibia (pes anserinus)

**NS**: Anterior branch of obturator nerve L2-L3 **Action**: Flexes, medially rotates and adducts hip



By Siffi (Siffi) cheatography.com/siffi/

Not published yet. Last updated 7th May, 2021. Page 40 of 100.



Gracillis TrPs

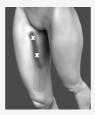

- Can be hot/stinging pain that travels along inside of thigh



By **Siffi** (Siffi) cheatography.com/siffi/

Not published yet. Last updated 7th May, 2021. Page 41 of 100.