Risk Factors

- Age <50 years old
- Repetitive stress
- At the Cx lordosis, discs are thinner posteriorly
- IV Foramina decrease in size caudally from C2-C3 - C6-C7
- Most disc herniations occur at C5-6/C6-7

Classification



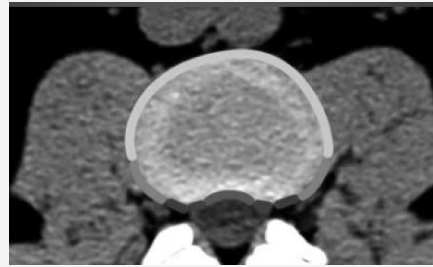

Red = Central

Blue = Subarticular

Green = Foraminal

Orange = Lateral

Yellow = Anterior

C

By **Siffi** (Siffi)
cheatography.com/siffi/

Not published yet.
Last updated 1st January, 2021.
Page 1 of 1.

Sponsored by **Readable.com**
Measure your website readability!
<https://readable.com>