

Anatomy vs. Physiology

anatomy: structure of an organism (what does it look like?)

physiology: function of an organism (what does it do?)

Human Body Systems		
digestive	immune	
circulatory	integumentary	
nervous	lymphatic	
excretory	reproductive	
respiratory	endocrine	
skeletal	muscular	

anatomy: physiology: kidneys 1) removes waste products from cellular metabolism (urea, water, carbon dioxide) ureters 2) filters blood bladder urethra lungs skin (sweat glands) liver (produces urea)

Excretory System Image

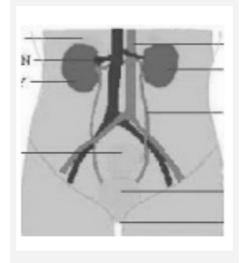

Skeletal System		
anatomy:	physiology:	
bones	1) protects organs	
cartilage	2) provides shape, support	
ligaments	3) stores materials (fats, minerals)	
	4) produces blood cells	
	5) allows movement	

Skeletal System Image

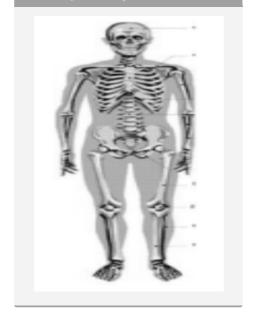

Endocrine System	
anatomy:	physiology:
glands (produce hormones)	regulates body activities using hormones. slow response, long lasting
~hypothalam	nus
~pituitary	
~thyroid	
~thymus	
~adrenal	
~pancreas	
~ovaries	

Endocrine System Image

~testes

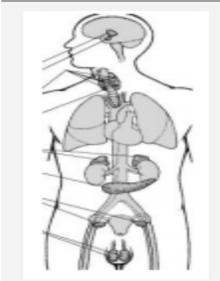

C

By julescrisfulla

Published 23rd November, 2020. Last updated 23rd November, 2020. Page 1 of 8. Sponsored by **ApolloPad.com**Everyone has a novel in them. Finish Yours!



Reproductive System

anatomy: physiology:

ovaries 1) allows organisms to (produce reproduce which prevents their eggs) species from becoming extinct

testes (produce sperm)

Reproductive System Image

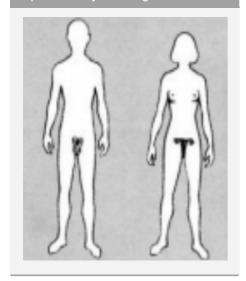

Negative Feedback

when the effector(s) activated by the control center oppose or eliminate stimulus

ex) blood sugar regulation

Negative Feedback Image (Blood Sugar Regulation)

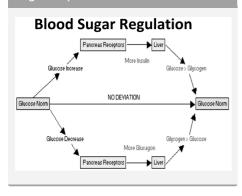

Regional Terms: Posterior View

otic: ear occipital: back of head head or base of skull vertebral: spinal scapular: acromial: point of column shoulder shoulder blade lumbar: brachial: arm olecranal: loin back of elbow dorsum/ manus: hand sacral: dorsal: between back hips gluteal: femoral: perineal: region buttock between anus thigh and external genitalia

plantar: sole

popliteal:

back of

knee

Regional Terms: Posterior View Image

sural: calf

calcaneal:

heel

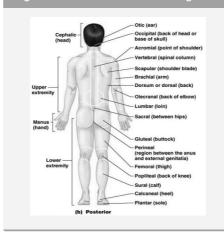

Inferior (Orientation and Directional Term)

also known as caudal

away from the head end or toward the lower part of a structure or the body; below

ex) the navel is inferior to the breastbone

Inferior (Orientation and Directional Term) Image



Intermediate (Orientation and Directional Term)

between a more medial and a more lateral

ex) the armpit is intermediate between the breastbone and shoulder

Intermediate (Orientation and Directional Term) Im



Superficial (Orientation and Directional

toward or at the body surface

ex) the skin is superficial to the skeleton

Superficial (Orientation and Directional Term) Img





By julescrisfulla

cheatography.com/julescrisfulla/

Published 23rd November, 2020. Last updated 23rd November, 2020. Page 2 of 8. Sponsored by **ApolloPad.com**Everyone has a novel in them. Finish Yours!



Deep (Orientation and Directional Term)

away from the body surface; more internal ex) the lungs are deep to the rib cage

Abdominopelvic Quadrants Image

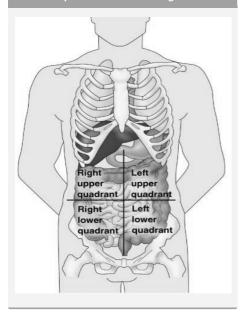

Deep (Orientation and Directional Term) Image



CT

full name:

computed tomography

how does it work?

different tissues absorb the electromagnetic radiation in various amount

what does it show?

shows cross sectional pictures of the body region scanned

CT (cont)

when is it used?

used to evaluate brain and abdominal problems without the need of exploratory surgery

CT Image

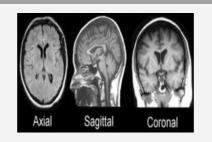

MRI

full name

magnetic resonance imaging

how does it work?

magnetic energy causes the spin of hydrogen molecules, and their energy is enhanced by radio waves; when the radio waves are turned off, energy is released and translated by a computer into a visual image

what does it show?

dense structures do not show and soft tissue, like the the brain, can be evaluated

when is it used?

to evaluate soft tissue, brain, intervertebral pads and cartilage to detect degenerative disease

MRI Image

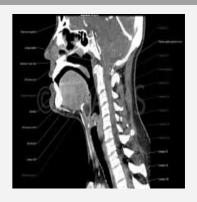

Levels of Organization

atoms -> molecules -> macromolecules -> organelles -> cells -> tissues -> organs -> organ systems -> organism

8 Necessary Life Functions (Human)

- 1) maintain boundaries: inside is separate from the outside
- 2) movement: whole body and cellular level
- 3) responsiveness/irritability: sense and respond to changes in the environment
- 4) digestion: breaking down food to nutrients
- 5) metabolism: breaking down and building molecules for energy
- 6) excretion: remove wastes from the body
- 7) reproduction: cellular or organismal level
- 8) growth: cellular or organismal level



By julescrisfulla

cheatography.com/julescrisfulla/

Published 23rd November, 2020. Last updated 23rd November, 2020. Page 3 of 8. Sponsored by **ApolloPad.com**Everyone has a novel in them. Finish
Yours!



Circulatory System

anatomy: physiology:

heart 1) transport materials to and

from cells

veins

arteries

capillaries

blood

Circulatory System Image

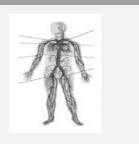

Respiratory System

anatomy: physiology:

nose 1) takes in oxygen and removes

carbon dioxide and water

trachea

bronchi

bronchioles

alveoli

lungs

Respiratory System Image

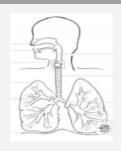

Immune System

anatomy: physiology:

white blood 1) fights off foreign invaders

cells in the body

~T cells

~B cells (produce antibodies)

~macrophages

skin

Immune System Image

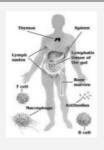

Lymphatic System

anatomy:	physiology:
lymph (liquid part of	1) stores and
blood - plasma, when	carries white blood
it is in lymph vessels)	cells that fight
	disease

Published 23rd November, 2020. Last updated 23rd November, 2020. Page 4 of 8.

Lymphatic System (cont)

lymph 2) collects excess fluid and
vessels returns it to blood (second circulatory system - reaches places
other one can't - between cells)

lymph nodes

contain white blood cells

Lymphatic System Image

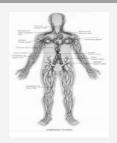

Positive Feedback

initial stimulus produces a response that exaggerates or enhances its effects; less common

ex) labor and delivery

Positive Feedback Image (Labor and Delivery)

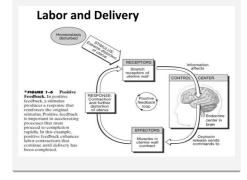

Sponsored by **ApolloPad.com**Everyone has a novel in them. Finish
Yours!

https://apollopad.com



By julescrisfulla

cheatography.com/julescrisfulla/



The Language of Anatomy

special terminology is used to prevent misunderstandings

exact terms are used for:

- ~position
- ~regions
- ~direction
- ~structures

Superior (Orientation and Directional Term)

toward the head end or upper part of a structure of the body; above

ex) the forehead is superior to the nose

Superior (Orientation and Directional Term)
Image



Anterior (Orientation and Directional Term)

also known as ventral

toward or at the front of the body; in front of ex) the breastbone is anterior to the spine

Anterior (Orientation and Directional Term)
Image



By julescrisfulla

cheatography.com/julescrisfulla/

Lateral (Orientation and Directional Term)

away from the midline of the body; on the outer side of

ex) the arms are lateral to the chest

Lateral (Orientation and Directional Term) Image



Distal (Orientation and Directional Term)

farther from the origin of a body part or the point of attachment of a limb to the body trunk

ex) the knee is distal to the thigh

Distal (Orientation and Directional Term) Image



fMRI Image

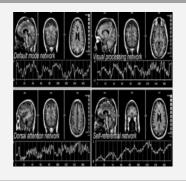

Published 23rd November, 2020. Last updated 23rd November, 2020. Page 5 of 8.

fMRI

full name:

functional magnetic resonance imaging

how does it work?

follows blood flow in the brain in real time

what does it show?

shows brain activity

when is it used?

to diagnose brain disease; can not be used in the presence of metal in the body, pacemakers, and tooth fillings

PET Scan Image

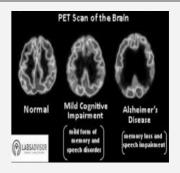

PFT Scan

full name:

positron emission tomography

how does it work?

requires an injection of short-lived radioisotopes that have been tagged to biological molecules (ie. glucose) in order to view metabolic processes

Sponsored by **ApolloPad.com**Everyone has a novel in them. Finish Yours!



PET Scan (cont)

what does it show?

provides insights into brain activity in people affected by mental illness, Alzheimer's disease, and epilepsy

when is it used?

to diagnose areas of impairment in the brain

Body Cavities Image

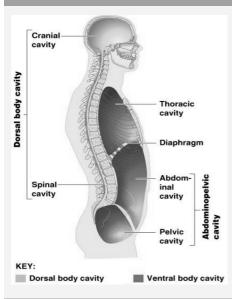

Body Cavities	
dorsal body cavity	ventral body cavity
~cranial cavity (brain)	~thoracic cavity (lungs)
~spinal cavity (spinal cord)	~abdominopelvic cavity
	~~abdominal cavity (abdomen)
	~~pelvic cavity (pelvis)

С

By julescrisfulla

cheatography.com/julescrisfulla/

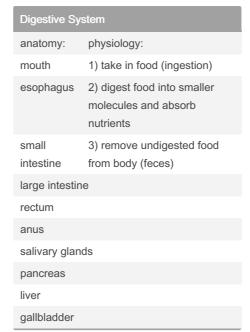

Digestive System Image

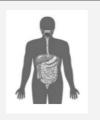

anatomy: physiology: brain 1) gathers and interprets information spinal 2) responds to information cord nerves 3) helps maintain homeostasis hypothalamus	Nervous System	
information spinal 2) responds to information cord nerves 3) helps maintain homeostasis	anatomy:	physiology:
cord nerves 3) helps maintain homeostasis	brain	7 0
, ,	•	2) responds to information
hypothalamus	nerves	3) helps maintain homeostasis

Published 23rd November, 2020. Last updated 23rd November, 2020. Page 6 of 8.

Nervous System Image

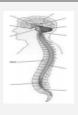

Muscular System		
anatomy:	physiology:	
cardiac	1) allows for movement by	
muscle	contracting	
smooth muscle		

Muscular System Image

skeletal muscle

tendons

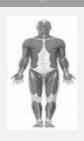

Integumentary System		
anatomy:	physiology:	
skin	barrier against infection (first line of defense)	
~epidermis	2) helps regulate body temperature	
~dermis	3) removes excretory waste (urea, water)	
~~sweat gland	4) protects against sun's UV rays	

Sponsored by **ApolloPad.com**Everyone has a novel in them. Finish Yours!



Integumentary System (cont)

~~sebaceous	5) produces vitamin
gland	D
~~hair follicle	

~~blood vessels

~~nerves

Integumentary System Image



Homeostasis

"homeo-" = same

"-stasis" = standing or status

goal: to maintain a relatively constant internal environment

Positive Feedback vs. Negative Feedback

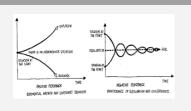

Regional Terms: Anterior View

axial: head, neck, and trunk

appendicular: appendages or limbs

nasal: nose	oral:	cervical:
	mouth	neck
frontal:	orbital:	buccal:
forehead	eye	cheek

C

By julescrisfulla

cheatography.com/julescrisfulla/

Regional Terms: Anterior View (cont) mental: chin acromial: axillary: point of armpit shoulder abdominal: sternal: thoracic: abdomen breastbone chest umbilical: brachial: mammary: breast naval (belly button) antebrachial: antecubital: carpal: front of forearm wrist elbow pollex: palmar: palm digital: thumb fingers coxal: hip pelvic: pelvis inguinal: groin femoral: thigh pubic: patellar: anterior genital region knee crural: leg fibular/peropedal: foot neal: side of leg tarsal: ankle digital: toes hallux: big toe

Regional Terms: Anterior View Image

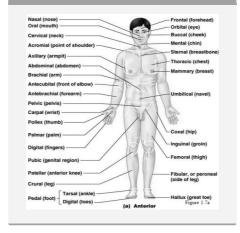

Published 23rd November, 2020. Last updated 23rd November, 2020. Page 7 of 8.

Posterior (Orientation and Directional Term)

also known as dorsal

toward or at the backside of the body; behind

ex) the heart is posterior to the breastbone

Posterior (Orientation and Directional Term)



Medial (Orientation and Directional Term)

toward or at the midline of the body; on the inner side of

ex) the heart is medial to the arm

Medial (Orientation and Directional Term) Image



Proximal (Orientation and Directional Term)

close to the origin of the body part or the point of attachment of a limb to the body trunk

ex) the elbow is proximal to the wrist (elbow is closer to shoulder or attachment point of arm than wrist is)

Proximal (Orientation and Directional Term) Image



Sponsored by **ApolloPad.com**Everyone has a novel in them. Finish Yours!



Ultrasound

full name:

ultrasonography

how does it work?

high frequency sound waves is its energy source; the sound waves go through the tissues without harming them, and the echoes are recorded

what does it show?

it shows visual images of body organs

when is it used?

preferred method for fetal evaluation

Ultrasound Image

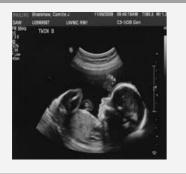

Xray Image

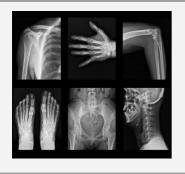

Xrav

full name:

radiograph

how does it work?

shadowy negative image of internal structures produced by directing electromagnetic waves of very short wavelength at the body

what does it show?

best to visualize hard, body structures and locate abnormally dense structures (tumors, tuberculosis nodules) in the lungs and breasts

when is it used?

to diagnose fractures and dense tumors

Body Planes Image

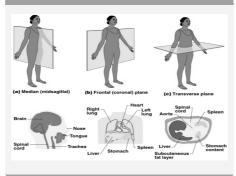



By julescrisfulla

cheatography.com/julescrisfulla/

Published 23rd November, 2020. Last updated 23rd November, 2020. Page 8 of 8. Sponsored by **ApolloPad.com**Everyone has a novel in them. Finish Yours!