

Name - Age / Gender

PMHx / PSHx

-

-

-

-

-

-

-

-

SocHx

Tobacco / Nicotine:

Alcohol:

Occupation:

Pulmonary Exposures:

Pets:

FamHx

Father:

Mother:

Siblings:

Children:

ALL

-

-

-

HPI

-

-

-

-

-

-

-

-

-

Focused PE

Labs



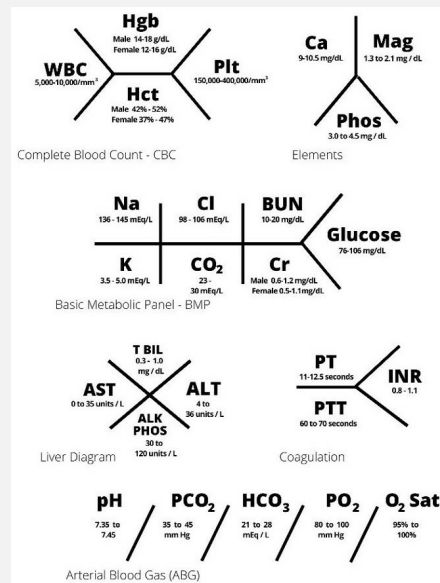

Imaging

CXR:

CT-Chest:

HRCT:

UIP (basilar-predominant subpleural reticulations, honeycombing, traction bronchiectasis, no GGO's)?

NSIP (basilar-predominant GGO's & traction bronchiectasis)?

PET/CT:

V/Q:

POCUS:

Echo & RHC

TTE/TEE:

- Est. sPAP (normal: < 30 mmHg):

- TAPSE (normal: >17 mm):

- Peak TRV (normal: < 2.8 m/s):

RHC:

- mPAP (PAH: >20 mmHg):

- PAWP (PAH: <15 mmHg):

- PVR (PAH: >2 WU's):

PFT's

FVC:

Pre-BD:

Post-BD:

FEV1:

Pre-BD:

Post-BD:

Ratio:

Pre-BD:

Post-BD:

Pleth:

TLC:

RV:

RV/TLC:

DLCO:

DLCO/VA:

A & P

#

-

-

-

#

-

-

-

#

-

-

-

General:

H/E/E/N/T:

Mallampatti Class (1-4):

ASA Class (1-5):

Neck:

Pulmonary:

Cardiovascular:

ABD:

Skin:

MSK:



By **drbenjaminhughes**

cheatography.com/drbenjaminhughes/

Not published yet.

Last updated 25th June, 2025.

Page 1 of 2.

Sponsored by **Readable.com**

Measure your website readability!

<https://readable.com>