

Veterinary Nursing - Reproductive System Anatomy Cheat Sheet by abi (a.nwb) via cheatography.com/171593/cs/36040/

Male

Testes (plus epididymis and vas deferens)

Penis

Prostate gland

Bulbourethral glands (cat/horse)

Bulbus glands (dog)

Vesicular glands (horse)

Canine

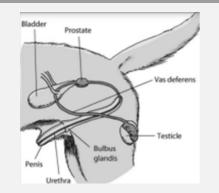

Feline

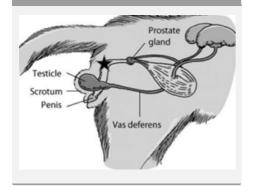

Equine

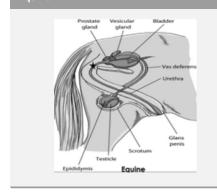

By abi (a.nwb)

cheatography.com/a-nwb/

Testicle Anatomy

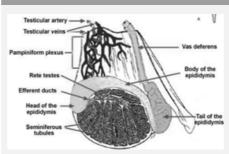

Penis Anatomy

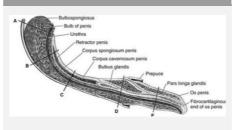

Female

Ovaries

Oviducts (Fallopian tubes)

Uterus (Horns and body)

Cervix

Vagina

Vulva

Canine and Feline

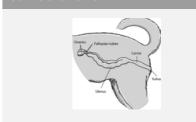

Canine and Feline

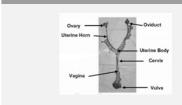

Fauine

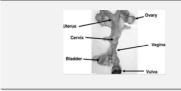

Not published yet.

Last updated 12th December, 2022.

Page 1 of 1.

Sponsored by **ApolloPad.com**Everyone has a novel in them. Finish Yours!

https://apollopad.com